

1/13

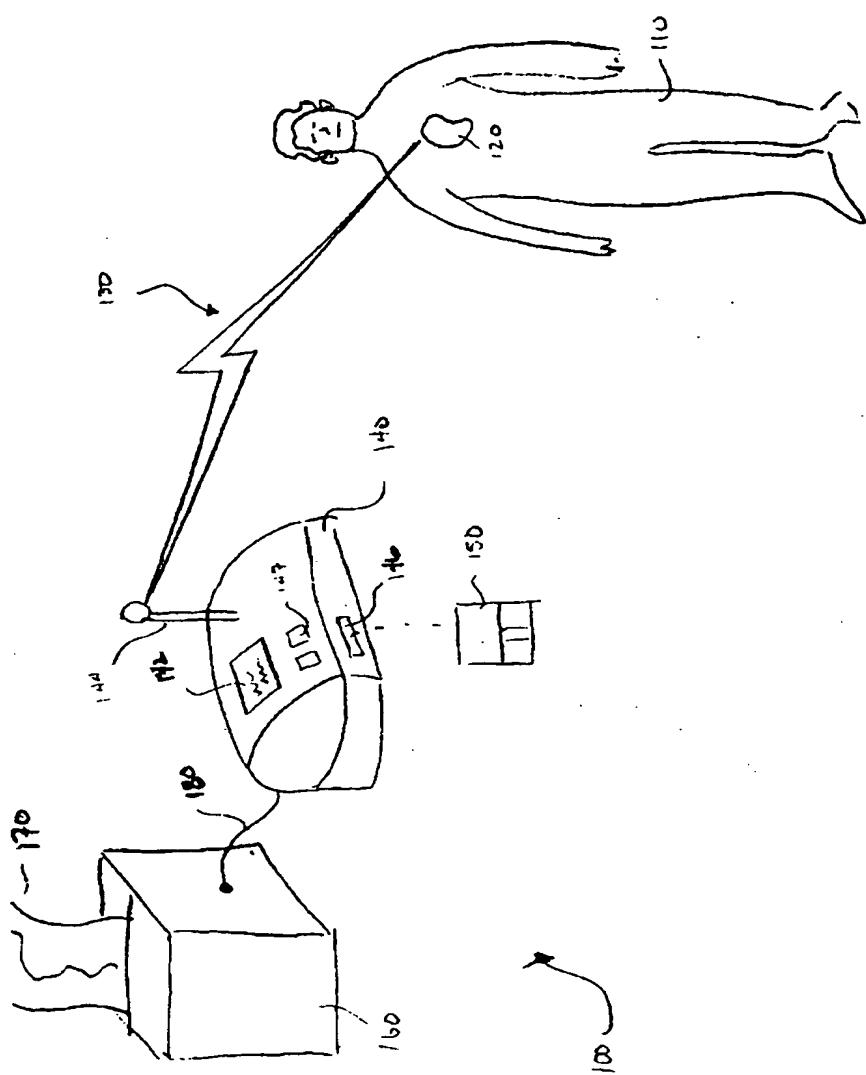

Fig. 1 (Pract. Aer.)

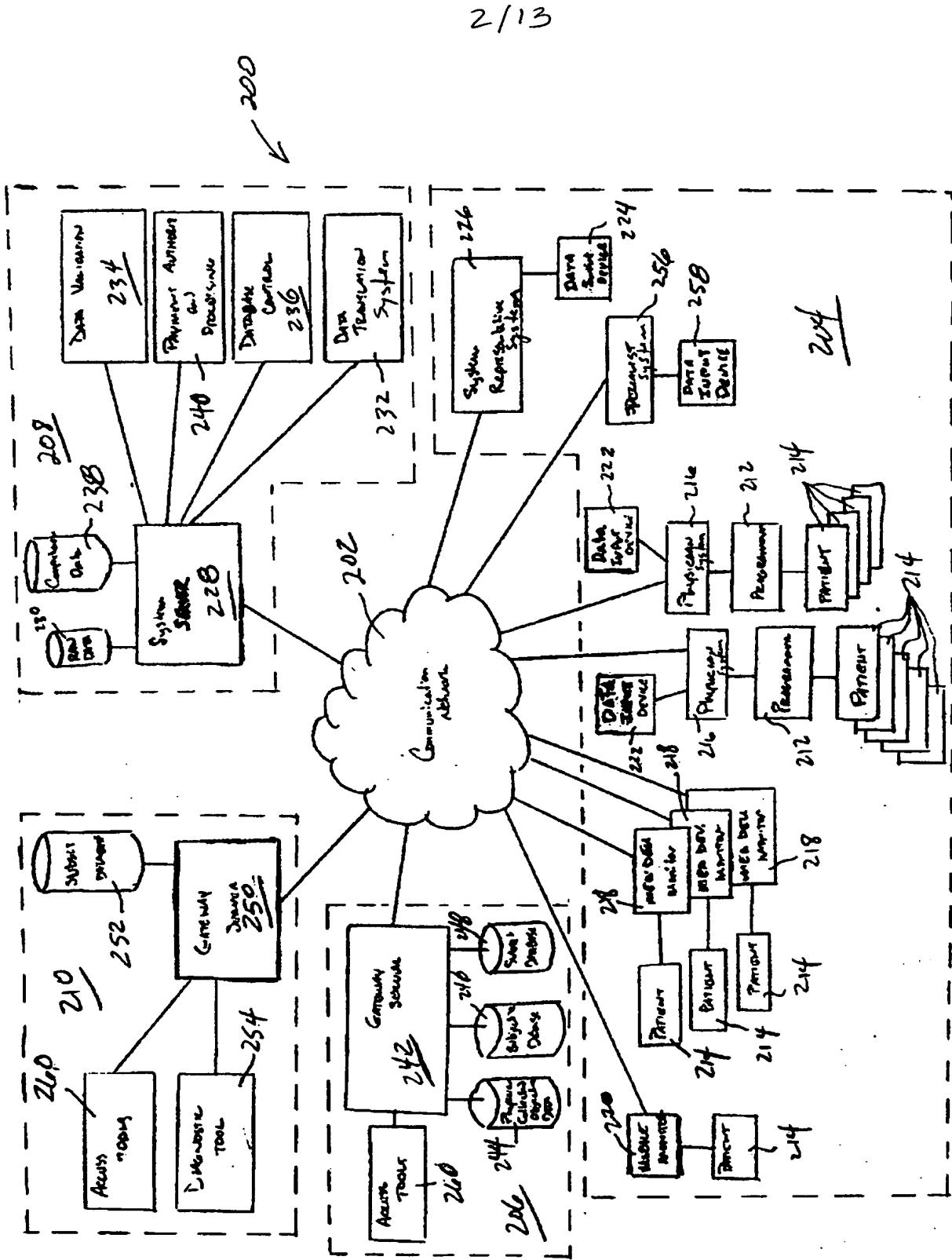

Fig. 2.

3/13

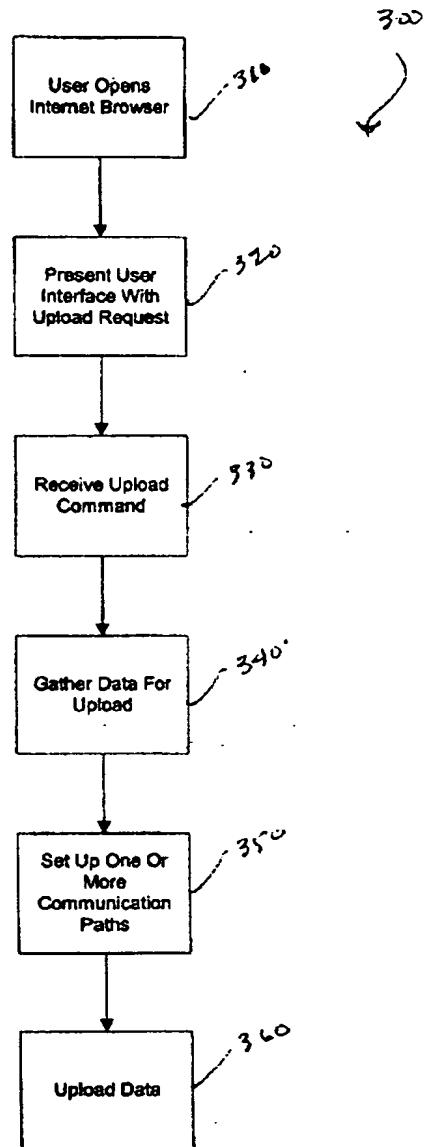

Fig. 3

4/13

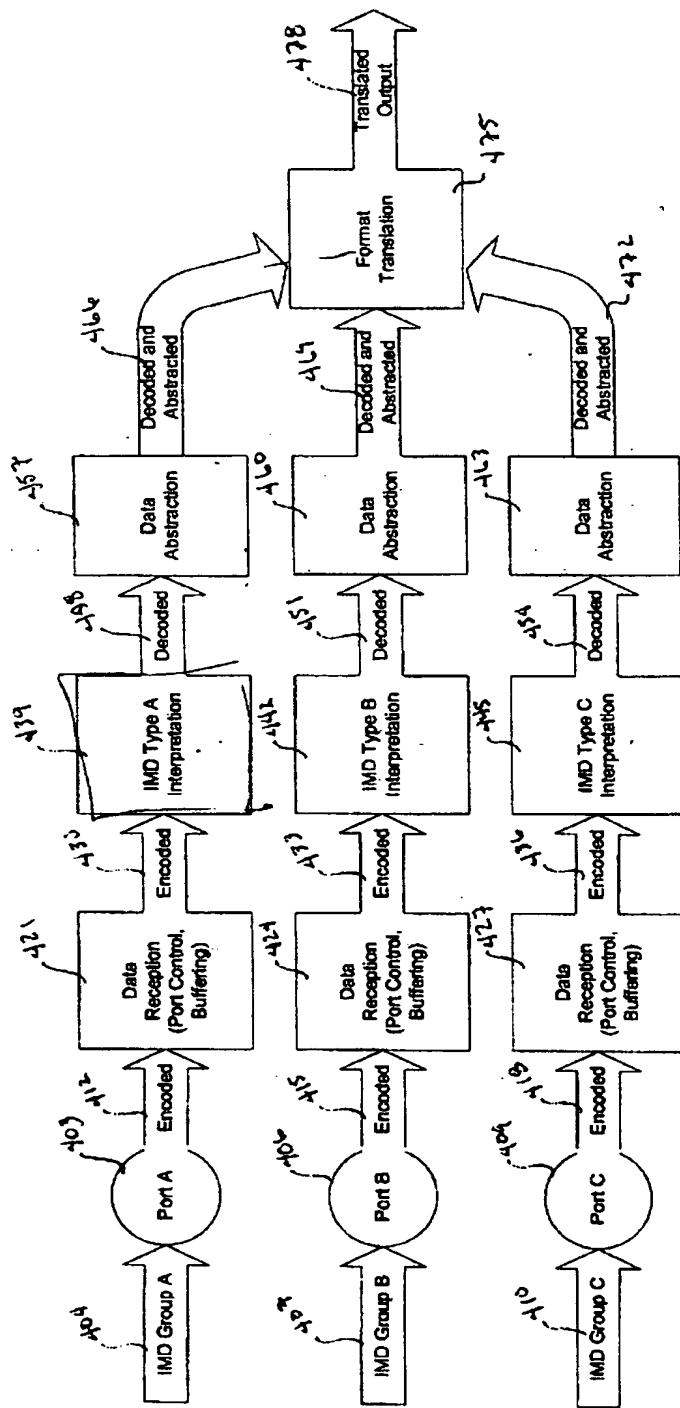

Fig. 4

5/13

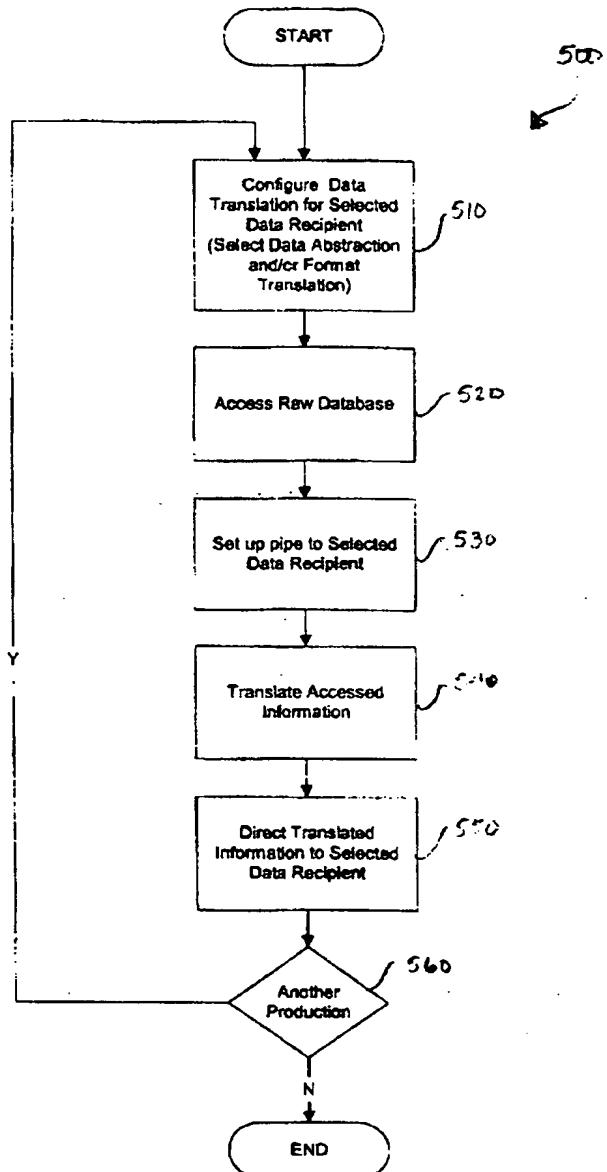

FIG. 5

6/13

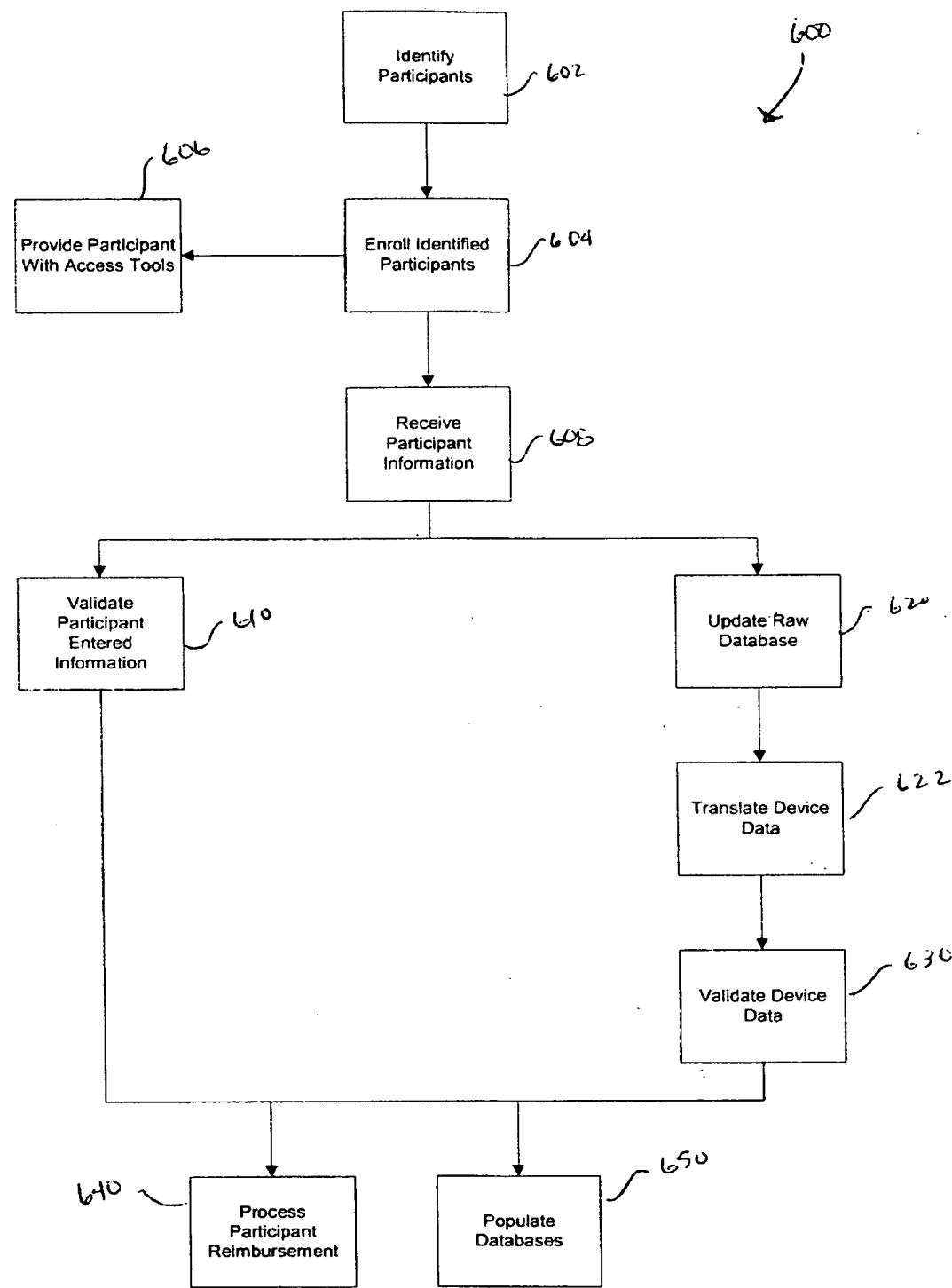

Fig. 6a

7/13

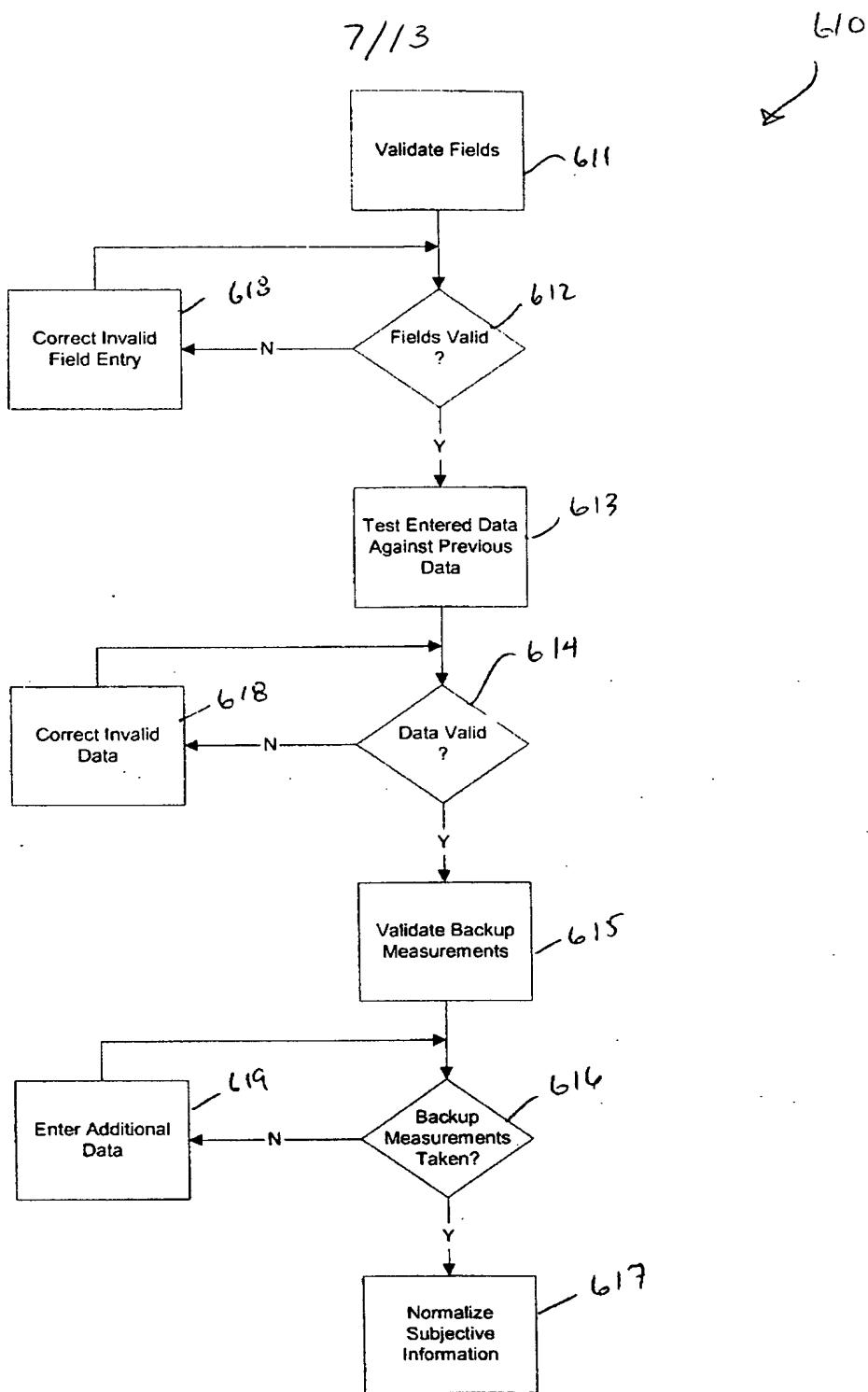

Fig. 6b

8/13

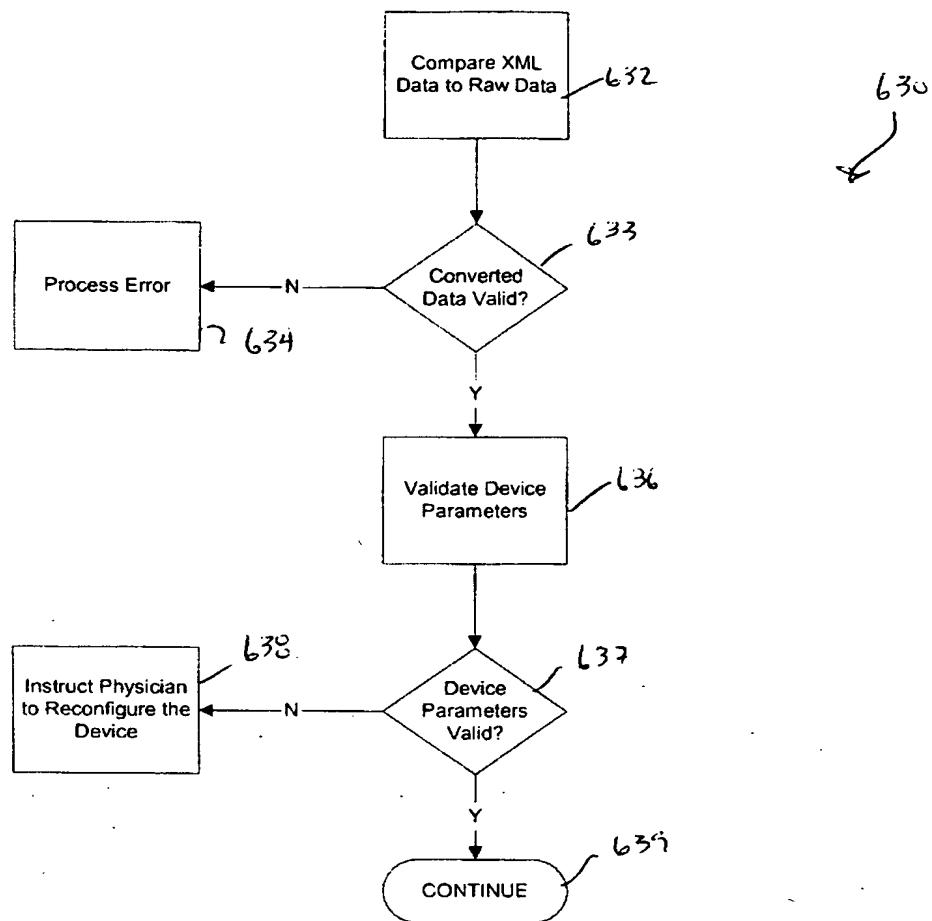

Fig. 6c

9/13

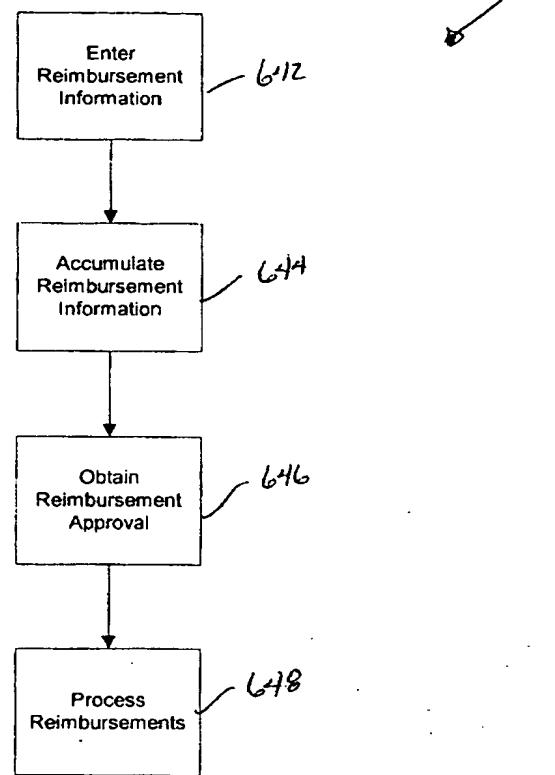

Fig. 6d

10/13

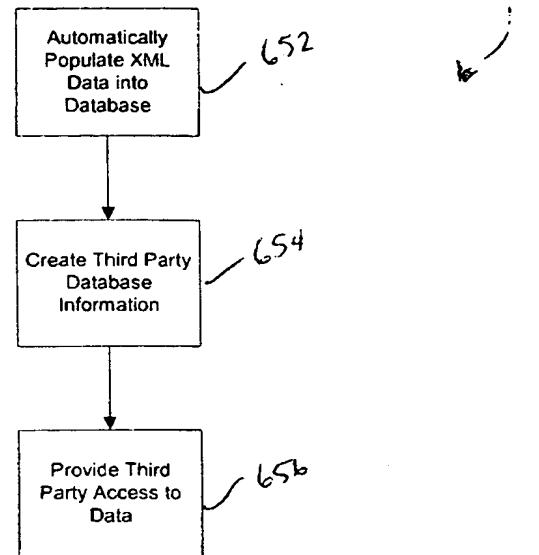

Fig. 6e

11/13

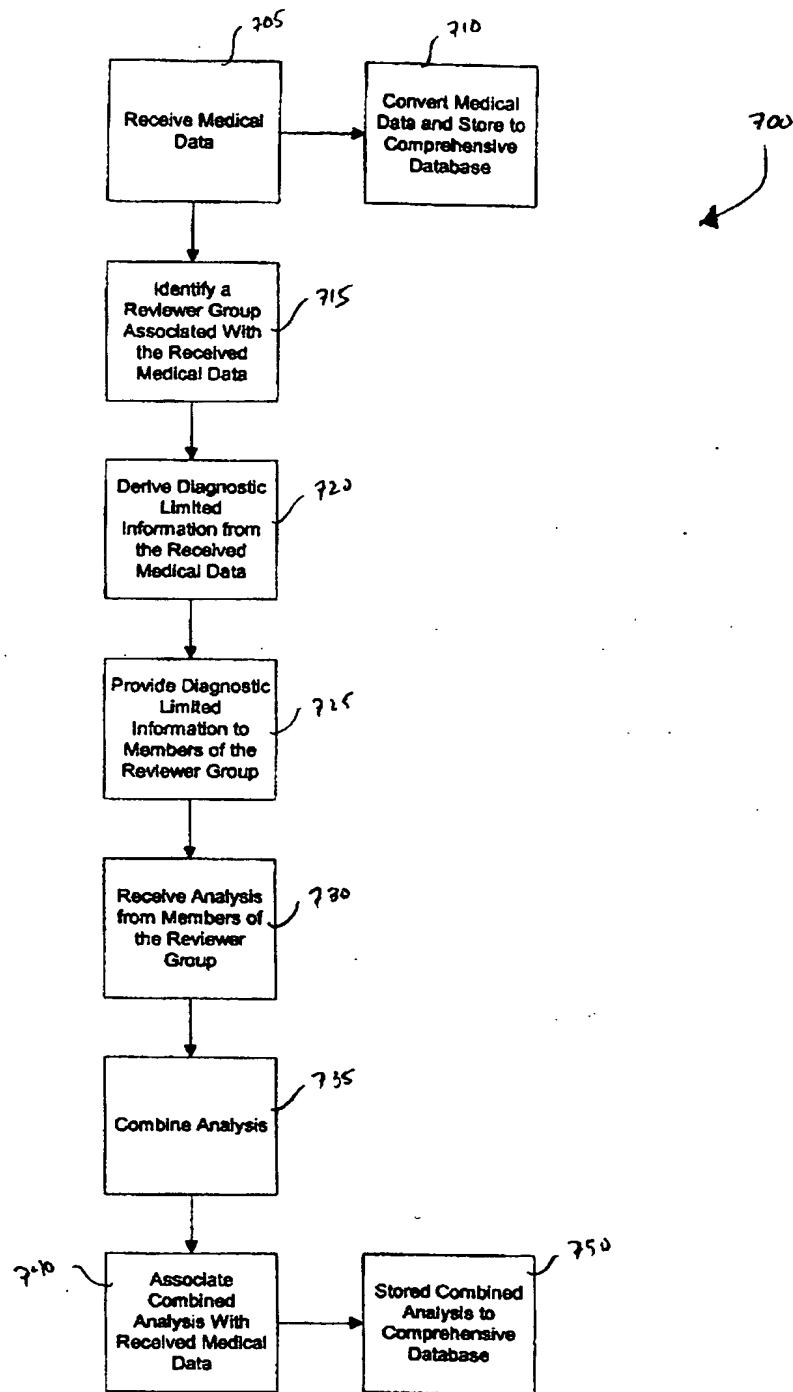

Fig. 7

12/13



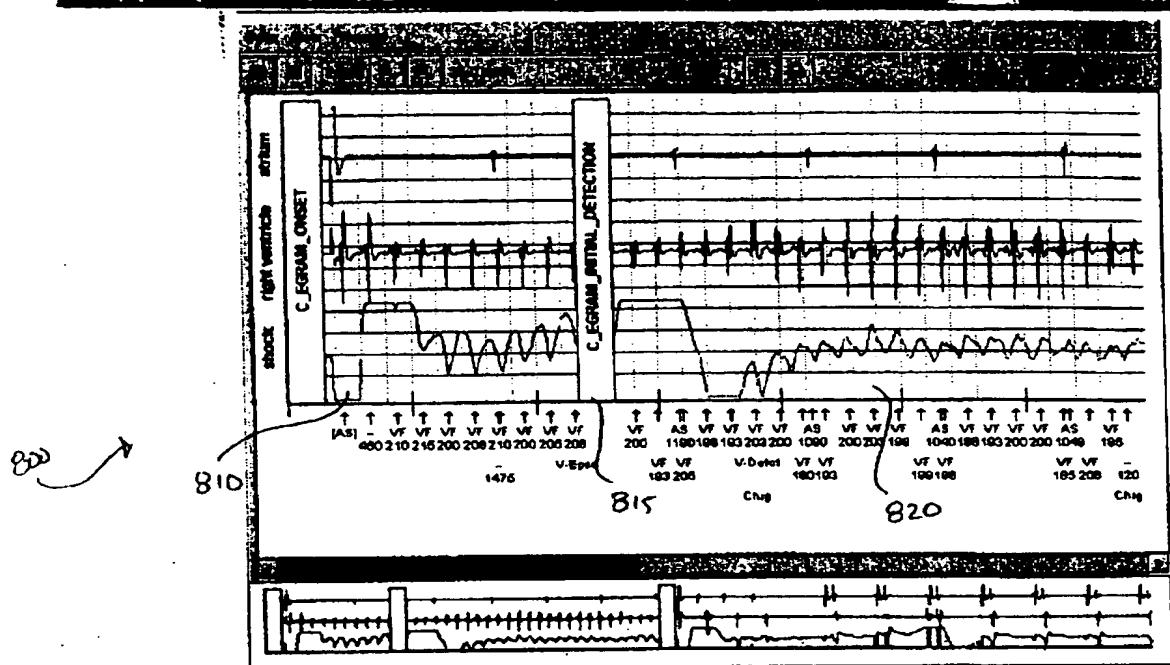

Please classify this EGM as one of the following arrhythmia types:

825

Notes:

53

835

Fig. 8

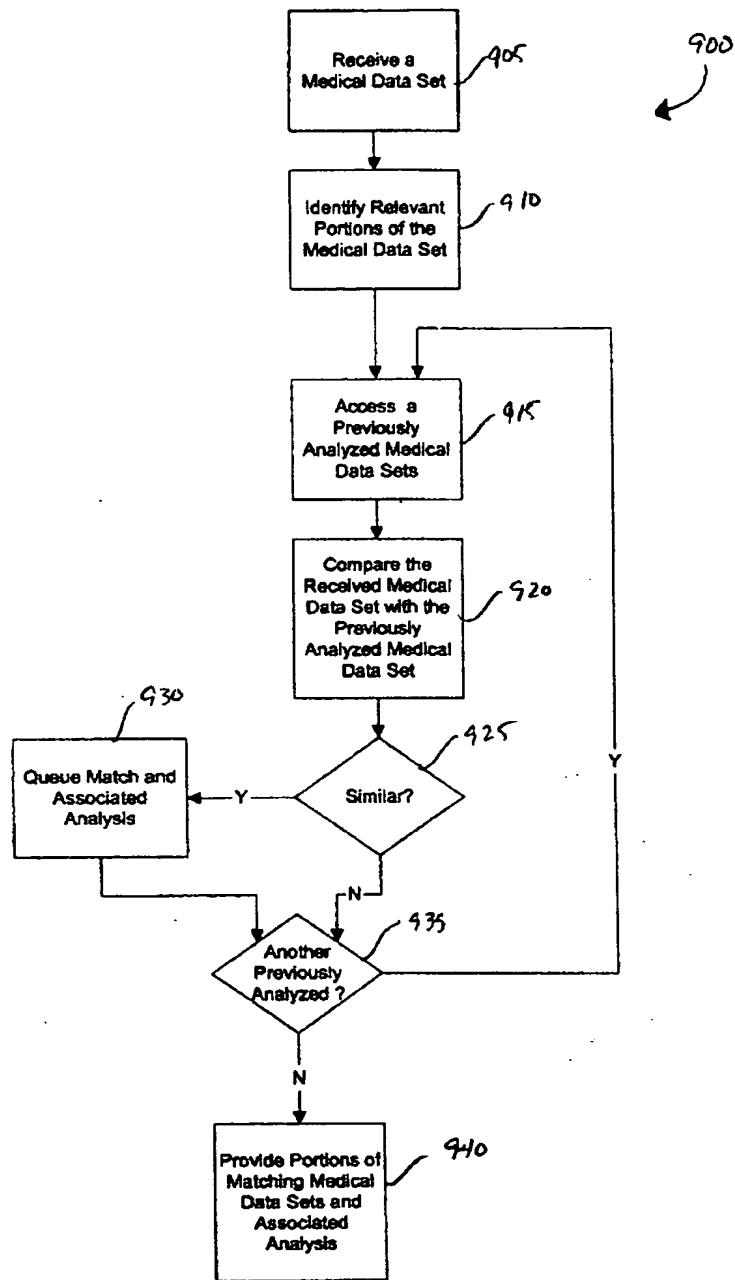

Fig. 9